# Clinicopathologic Correlation of White, Non scrapable Oral Mucosal Surface Lesions: A Study of 100 Cases

MOHAMMED ABIDULLAH<sup>1</sup>, VANDANA RAGHUNATH<sup>2</sup>, TANVEER KARPE<sup>3</sup>, SYED AKIFUDDIN<sup>4</sup>, SHAHID IMRAN<sup>5</sup>, VENKATA NAGA NALINI DHURJATI<sup>6</sup>, MOHAMMED AHTESHAM ALEEM<sup>7</sup>, FARHEEN KHATOON<sup>6</sup>

#### **ABSTRACT**

**Introduction:** White, non scrapable lesions are commonly seen in the oral cavity. Based on their history and clinical appearance, most of these lesions can be easily diagnosed, but sometimes diagnosis may go wrong. In order to arrive to a confirmative diagnosis, histopathological assessment is needed in many cases, if not all.

**Aims:** 1) To find out the prevalence of clinically diagnosed oral white, non scrapable lesions. 2) To find out the prevalence of histopathologically diagnosed oral white, non scrapable lesions. 3) To correlate the clinical and histopathological diagnosis in the above lesions.

Materials and Methods: A total of 100 cases of oral white, non scrapable lesions were included in the study. Based on their history and clinical presentation, clinical provisional diagnosis was made. Then biopsy was done and confirmatory histopathological diagnosis was given and both were correlated.

In order to correlate clinical and histopathological diagnosis Discrepancy Index (DI) was calculated for all the cases.

**Results:** Based on clinical diagnosis, there were 59 cases (59%) of leukoplakia, 29 cases (29%) of lichen planus and six cases (6%) of lichenoid reaction; whereas, based on histopathological diagnosis, there were 66 cases (66%) of leukoplakia epithelial hyperplasia and hyperkeratosis (leukoplakia) and 30 cases (30%) of lichen planus. Seventy eight clinically diagnosed cases (78%) correlated with the histopathological diagnosis and 22 cases (22%) did not correlate. The total discrepancy index was 22%.

**Conclusion:** A clinician needs to be aware of oral white, non scrapable lesions. Due to the overlapping of many clinical features in some of these lesions and also due to their malignant potential, a histopathological confirmative diagnosis is recommended.

Keywords: Frictional keratosis, Leukoedema, Leukoplakia, Lichenoid reaction, Lichen planus

#### INTRODUCTION

Oral mucosal surface lesions may be categorized generally as scrapable or non scrapable, white or red. White lesions are normally seen in the oral cavity and are often found as an incidental finding on routine examination. They may be benign, premalignant or malignant in nature. White, non scrapable lesions include linea alba, leukoedema, frictional keratosis, leukoplakia, oral submucous fibrosis, lichen planus and carcinomas [1].

Due to the fact that some of these lesions may turn in to malignancy affecting the lifestyle and mortality of the patient, all these lesions should be taken seriously and diagnosed based on history, clinical and histopathological findings. Review of the literature has shown that there are very few epidemiological studies on oral mucosal lesions and in particular white lesions. Few prevalence related studies have been done on potentially malignant conditions, rarely correlating their clinicopathologic correlation [2,3].

To the best of our knowledge there is no study on clinico-pathologic correlation of white, non scrapable oral mucosal surface lesions in Southern India, particularly in Andhra Pradesh and ours is the first such correlative study.

## **AIMS AND OBJECTIVES**

- To find out the prevalence of clinically diagnosed oral white, non scrapable lesions.
- To find out the prevalence of histopathologically diagnosed oral white, non scrapable lesions.
- To correlate the clinical and histopathological diagnosis in the above lesions.

#### **MATERIALS AND METHODS**

This clinico-pathologic correlation study included 100 cases of white, non scrapable lesions from various dental colleges in

Andhra Pradesh by a single observer. After obtaining institutional ethical clearance and informed consent from all the subjects, a detailed case history of each patient was recorded. Provisional diagnosis was made on clinical examination. For confirmation of the provisional diagnosis, patients were subjected to incisional biopsy and immediately the specimens were sent for processing and histopatholgically examined. Biopsy was performed in all the cases from representative areas and the tissue was fixed in 10% formalin, then the tissue was processed, sectioned and stained with haematoxylin and eosin. The clinico-pathologic correlation was carried out by finding out the discrepancy index.

#### Interpretation of Staining

All the haematoxylin and eosin stained slides belonging to 100 study cases were observed by two independent observers. They were observed under binocular microscope (Olympus BX51 Research microscope). Each slide was first viewed under low power objective (5X) and then subsequently observed under high power objectives (10X, 40X). All the tissue sections in each slide were scanned and the best one was taken for noting down the findings and giving histopathological diagnosis. The confirmatory histopathological diagnosis was arrived at by the concurrence of two observers.

#### RESULTS

Among 100 cases, 71 cases (71%) were males and 29 (29%) were females. Based on the clinical diagnosis, there were 59 cases (59%) of leukoplakia, 29 cases (29%) of lichen planus, six cases (6%) of lichenoid reaction, four cases (4%) of frictional keratosis and two cases (2%) of tobacco pouch keratosis.

Based on histopathological diagnosis, there were 66 cases (66%) of epithelial hyperplasia and hyperkeratosis (leukoplakia), 30 cases (30%) of lichen planus, two cases (2%) of lichenoid reaction

SI.No	Lesion Type	Clinical Diagnosis	Histopathological Diagnosis	
1	Leukoplakia	59(59%)	66(66%)	
2	Lichen planus	29(29%)	30(30%)	
3	Lichenoid Reaction	6(6%)	2(2%)	
4	Frictional keratosis	4(4%)	2(2%)	
5	Tobacco pouch keratosis	2(2%)	-	
	Total	100	100	

[Table/Fig-1]: Total number of cases included in the study and distribution of these cases according to Clinical Diagnosis (CD) and confirmatory Histopathological Diagnosis (HPD).

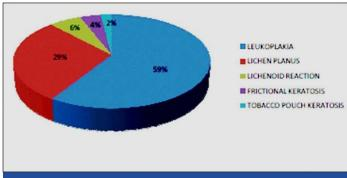

[Table/Fig-2]: Graph showing distribution of cases according to clinical diagnosis.

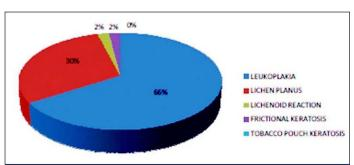

[Table/Fig-3]: ] Graph showing distribution of cases according to histopathological diagnosis.

S.No	Lesion Type	No. of cases based on CD	No. of CD cases correlated with HPD	No. of CD cases not correlated with HPD
1	Leukoplakia	59(59%)	54(92%)	5(8%)
2	Lichen planus	29(29%)	21(73%)	8(27%)
3	Lichenoid Reaction	6(6%)	1(16%)	5(84%)
4	Frictional keratosis	4(4%)	2(50%)	2(50%)
5	Tobacco pouch keratosis	2(2%)	0	2(100%)
	Total	100(100%)	78(78%)	22(22%)

[Table/Fig-4]: Distribution of cases based on correlation between Clinical Diagnosis (CD) and Histopathological Diagnosis (HPD).

(histologically similar to lichen planus but with known causative agents), two cases (2%) of frictional keratosis (hyperkeratosis without dysplasia) cases [Table/Fig-1-3].

# Correlation between clinical diagnosis and histopathological diagnosis.

Among 100 cases included in the study, 78 cases (78%) correlated and 22 cases (22%) did not correlate with the histopathological diagnosis [Table/Fig-4,5].

The total discrepancy index (DI) (the number of incompatible diagnosis/the number of total sample) X100 was 22%.

#### Histopathological diagnosis of non correlating cases

Among 22 non correlating cases [Table/Fig-6],

 Five cases with a clinical diagnosis of leukoplakia were diagnosed as lichen planus,

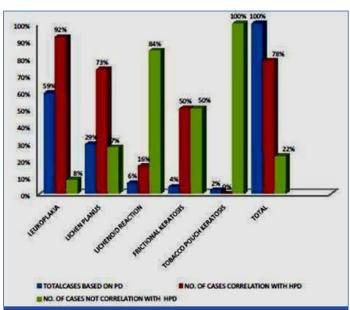

**[Table/Fig-5]:** Graph showing Distribution of cases based on correlation between Clinical Diagnosis (CD) and Histopathological Diagnosis (HPD) and their correlation.

Sno	Lesion Type	Total	Leukoplakia	Lichen planus	Lichenoid Reaction
1	Leukoplakia	5	-	5	-
2	Lichen planus	8	7	-	1
3	Lichenoid Reaction	5	2	3	-
4	Frictional keratosis	2	2	-	-
5	Tobacco pouch keratosis	2	1	1	-
	Total	22	12	9	1

- [Table/Fig-6]: Histopathological diagnosis of non correlating cases.
- 2. Eight cases of lichen planus were diagnosed as seven cases of leukoplakia and one case of lichenoid reaction.
- 3. Five cases of lichenoid reaction were diagnosed as two cases of leukoplakia and three cases of lichen planus,
- Two cases of frictional keratosis were diagnosed as leukoplakia and
- 5. Two cases of tobacco pouch keratosis as one case of leukoplakia and one case of lichen planus.

# **DISCUSSION**

In day to day practice, one should have an adequate knowledge of the incidence and appearance of the most frequently occurring oral lesions, especially the white lesions. With so many additions and modifications of terminologies and classifications, these lesions pose a challenge.

Oral lesions are caused by a wide variety of factors like effects of ageing, trauma, infections, neoplasia, systemic diseases, chemical and thermal agents, habits like areca nut, tobacco, alcohol, etc., [2,4]. These include lesions that show a minor change in colour like linea alba, leukoedema, amalgam tattoo, fordyce's spots, reactive lesions like frictional keratosis, irritation fibromas, ulcerative lesions like traumatic ulcer, aphthous ulcer, benign lesions like papillomas, potentially malignant conditions like erythroplakia, leukoplakia, oral submucous fibrosis, lichen planus, and neoplastic lesions like oral squamous cell carcinomas [5,6].

"White, non scrapable oral mucosal surface lesions" show an abnormal area of oral mucosa that appears whiter than the surrounding tissue, which cannot be easily removed, usually is slightly raised not exceeding 2-3mm in thickness [6].

They frequently occur as solitary and rarely as multiple lesions, widely varying in size from few mm to cm and appear as papules,

plaques or verrucous lesions. The surface of these lesions may be smooth to rough, fissured or wrinkled [7,8].

They generally present a slow, progressive growth pattern, but may also show invasive nature. Most of these lesions can be diagnosed based on their clinical presentation. Cases have been reported where these lesions were wrongly diagnosed after assessing their histo-pathological features. Hence, it is recommended to perform a biopsy for confirming the clinical diagnosis [9].

White, non scrapable lesions are frequently encountered by dental surgeons, dermatologists and ENT professionals. Though many studies on oral soft tissue mucosal lesions have been carried out both in abroad and in India, most of them have been carried out on solitary lesions like leukoplakia or lichen planus or as a whole on premalignant conditions [10-14]. Very few studies have been done solely on oral white, non scrapable mucosal lesions which comprise a major fraction of white lesions.

Our clinico-pathologic correlation study was carried out to study the characteristics of the commonly seen oral white, non scrapable surface mucosal lesions. It included: 1) Leukoplakia; 2) Lichen planus; 3) Lichenoid reaction; 4) Squamous carcinoma; 5) Frictional keratosis; 6) Tobacco pouch keratosis; 7) Hairy leukoplakia; 8) Nicotinic stomatitis; 9) Leukoedema; 10) Verrucous carcinoma [15-18]. Among all the mentioned lesions, we noticed mainly leukoplakia, lichen planus, frictional keratosis, lichenoid reaction and tobacco pouch keratosis. We did not include oral submucous fibrosis cases, considering the fact that it mainly has altered connective tissue rather than epithelial component.

The following observations were noted:

# **Demographics**

With respect to age, a mean age of 40.1 years was found. Whereas Gurung P et al., found mean age to be 50 years in their study [19]. With respect to sex distribution; a predominant male predilection (71 cases, 71%) was noted, with female predilection of only 29 cases (29 %). This observation was similarly noted in few other studies [1,19], whereas Simi SM et al., found a female preponderance in their study [18]. With regard to site distribution, buccal mucosa was the predominant affected site in 68/100 (68%) followed by commissural mucosa (12/100 cases, 12%), palatal mucosa (7/100cases, 7%), gingival mucosa (6/100 cases, 6%), retro molar mucosa (5/100 cases, 5%), tongue (4/100 cases, 4%), alveolar mucosa (3/100cases, 3%), vermilion mucosa (2/100 cases, 2%) and lastly floor of the mouth (1/100cases, 1%). Gurung P et al., also found buccal mucosa as the commonest site in their study [19].

# **Diagnosis**

- Based on clinical diagnosis, the most common lesion diagnosed turned out to be leukoplakia (66,66%). This was in accordance with some studies, as most of them were prevalence based studies; comparisons could not be drawn [19,20].
  - As most of the studies showed leukoplakia as the most common finding and owing to its malignant potential and it being due to consuming tobacco in various forms, educative measures have to be taken both at individual level as well as community level for eradicating it.
- 2. Based on histopathological diagnosis, there were 66 cases (66%) of epithelial hyperplasia and hyperkeratoses (with (30%) and without (36%) dysplasia) (compatible with clinical diagnosis of leukoplakia). Our finding was in accordance with few other studies [21-23]. Very few prevalence based studies in this context like that of Bocor Bratic M averts an adequate comparison [20].
- 3. Among 100 cases included in the study, 78 cases (78%) correlated and 22 cases (22%) did not correlate with the

- histopathological diagnosis. The total Discrepancy Index (DI) was 22%, which was more compared to the study of Bocor Bratic M et al., [20].
- 4. With regard to correlation between clinical diagnosis and histopathological diagnosis based on individual lesion type,
  - A) Among 59 of clinically diagnosed cases of leukoplakia, 54 cases (91%) correlated and five cases (8%) did not correlate, with a DI of 8.47% (5/59X100). Similar studies by and Bokor Bratic M and Onofre et al., showed a higher DI of 17.6% and 24.4 % respectively [20,21].
  - B) Among 29 cases of lichen planus, 21 cases (73%) correlated and nine cases (27%) did not correlate with a DI of 31%.
  - C) Among 6 cases of lichenoid reaction one case (16%) correlated and five cases (84%) did not correlate with a DI of 83.3%.
  - D) Among four cases of frictional keratosis; two cases (50%) correlated and two cases (50%) did not correlate with a DI of 50% and
  - E) Among two cases of tobacco pouch keratosis; all cases (100%) did not correlate with the histopathological diagnosis with a DI of 100%.
    - As survival rate of oral cancers depend on early detection and management, hence a correct diagnosis based on clinicopathologic findings will improve the prognosis of these cases.
- 5. Non correlating cases might be due to the fact that few white lesions have overlapping clinical features like frictional keratosis and leukoplakia, lichen planus and lichenoid reaction etc. Hence it is strongly recommended to give a confirmatory diagnosis by correlating clinical and histopathological findings to avert misdiagnoses [22,23].
- 6. In our study greater prevalence of tobacco and alcohol consumption was observed in males compared to females. This was in accordance with few other clinical studies [19,20].
- 7. Histopathologically, among 66 leukoplakia cases, majority (36/66 cases, 56%) showed a hyperplastic and hyperkeratinised oral epithelium followed by atrophic and hyperkeratinized oral epithelium (23/66, 34%), thus justifying that increase in keratin could make a lesion appear white. Similar observations were made by other studies [1,5]. We noticed mild dysplastic features in 11 cases and moderate dysplasia in seven cases.
- 8. Lichen planus lesions were predominant in 3<sup>rd</sup>, 4<sup>th</sup> and 5<sup>th</sup> decades of life, males (60%) were more affected than females (40%), buccal mucosa (90%) was the common site affected followed by palatal mucosa (6%) and our findings were in accordance with many clinical studies [8-10].
- 9. Histopathological observations of lichen planus lesions showed an atrophic and hyperkeratinized epithelium (20/30 cases, 67%), followed by hyperplastic and hyperkeratinised epithelium (10/30 cases, 33%) with basal cell degeneration (27/30 cases, 97%). Majority of cases (28/30 cases, 92%) showed exocytosis of inflammatory cells into epithelium, (28/30 cases, 94%) showed intense, sub-epithelial band like predominantly a lympho-plasmacytic infiltrate. Similar observation was noted in few other studies [18,23].
- 10. Frictional keratosis was noted in 3<sup>rd</sup> and 4<sup>th</sup> decade, males were predominant (3/4 cases), with buccal mucosa (3/4 cases) as the principal site followed by retro molar area (1/4 cases). Histo-pathologically these lesions showed a hyperplastic, hyperkeratotic epithelium with parakeratosis, neither a prominent granular cell layer nor orthokeratosis was observed. Similar observations were recorded by Sudhakar S et al., [24].

- 11. Lichenoid Reaction or lichenoid lesions were commonly seen in 37-40 years age group, mainly affecting males (100%), all the cases showed buccal mucosal (100%) involvement. Histo-pathologically these lesions showed an atrophic and hyperkeratotic epithelium and an intense diffuse predominantly lympho-plasmacytic infiltrate. Similar observations were noted by few other authors [12-15].
- Owing to very few cases recorded under frictional keratosis and lichenoid reaction adequate comparisons with other clinical studies could not be made.

## CONCLUSION

Our study on 'correlation of white, non scrapable oral mucosal surface lesions' is the first study of its kind. An attempt has been made to clearly state what is a "white, non scrapable oral mucosal surface lesion" along with a mention of the lesions comprising this group. The histo-pathological diagnosis given to all lesions in the context of the clinical diagnosis helped in an accurate judgment of discrepancies between clinical and histopathologic diagnoses (DI).

The results of our study proved that a larger sample size would have served the purpose better and in the context of non existence of such studies, more work is needed to be done in near future. A clinician needs to be aware of the importance of all steps in arriving at a clinical diagnosis like proper history taking, thorough clinical observation and invariably needing a confirmative histopathological confirmation. A wrong diagnosis may lead to a wrong treatment, which may not only cause physical trauma to the patient but may also be fatal especially in lesions with malignant potential.

Owing to the serious nature of these potentially malignant conditions, we suggest the use of biologic markers in properly diagnosing them and also suggest that their management should be properly planned based on both clinical and histopathological criteria.

#### **REFERENCES**

- Reichart PA. Oral mucosal lesions in a representative cross-sectional study of aging Germans. Commun Dent Oral Epidemiol. 2000;28:390–98.
- [2] Freitas MD, Blanco- Carrion A, Gandara- Vila P, Antunez-Lopez J, Garcia-Garcia A, Gandara Rey JM. Clinicopathlologic aspects or oral leukoplakia in smokers and non smokers. Oral Surg Oral Med Oral Pathol Oral Radiol Endod. 2006;102(2):199-203.
- [3] Mehta FS, Daftary DK, Shroff BC, Sanghvi LD. Clinical and histological study of oral leukoplakia in relation to habits: A five year follow up. Oral Surg Oral Med Oral Pathol. 1969;28(3);372-88.
- [4] Harris CK, Warnakulasuriya KA, Cooper DJ, Peters TJ, Gelbier S. Prevalence of oral mucosal lesions in alcohol misusers in south London. J Oral Pathol Med. 2004;33:253-59.

- [5] Jainkittivong A, Aneksuk V, Langlais RP. Oral mucosal conditions in elderly dental patients. Oral Dis. 2002;8:218–23.
- [6] Scott J, Cheah SB. The prevalence of oral mucosal lesions in the elderly in a surgical biopsy population: a retrospective analysis of 4042 cases. *Gerodontology*. 1989;8(3):73–78.
- [7] Schepman KP, Bezemer PD, van der Meij EH, Smeele LE, van der Waal I. Tobacco usage in relation to the anatomical site of oral leukoplakia. *Oral Dis*. 2001;7(1):25-27.
- [8] AL Mathew, Pai KM, Sholapurkar AA, Vengal M. The prevalence of oral mucosal lesions in patients visiting a dental school in southern India. *Indian Journal of Dental Research*. 2008;19(2):99-103.
- [9] Ikeda N, Ishii T, Iida S, Kawai T. Epidemiological study of oral leukoplakia based on mass screening for oral mucosal diseases in a selected Japanese population. Community Dent Oral Epidemiol. 1991;19:160–63.
- [10] Hogewind WF, van der Waal I. Prevalence study of oral leukoplakia in a selected population of 1000 patients from The Netherlands. Community Dent Oral Epidemiol.1988;16:302–05.
- [11] Schepman KP, van der Meij EH, Smeele LE, van der Waal I. Prevalence study of oral white lesions with special reference to a new definition of oral leucoplakia. Eur J Cancer B Oral Oncol. 1996;32B:416-19.
- [12] Joshy VR, Hari S. White lesions of the oral cavity diagnostic appraisal & management strategies. *Journal of Clinical Dentistry*. 2005;1(1):27-30
- [13] Axell T. Occurrence of leukoplakia and some other oral white lesions among 20,333 adult Swedish people. Community Dent Oral Epidemiol. 1987;15:46– 51
- [14] Jayanthi P, Ranganathan K. Differential diagnosis of white lesions of oral mucosa. J Orofac Sci. 2010;2:58–63.
- [15] Ikeda N, et al. Prevalence study of oral mucosal lesions in a selected Cambodian population. Community Dent Oral Epidemiology. 1995;23:49-54.
- [16] Ismail SB, Kumar SKS, Zain RB. Oral lichen planus and lichenoid reactions: aetiopathogenesis diagnosis, management and malignant transformation. *Journal of Oral Science*. 2007;49(2):89-106.
- [17] Patel P, Patel V. Oral Mucosal lesions among residence of a town in north gujarat. Natl J Med Res. 2011;1(1):3-6.
- [18] Simi SM, Nandakumar G, Anish TS. White lesions in the oral cavity: A clinicopathological study from a tertiary care dermatology centre in Kerala, India. *Indian J Dermatol*. 2013;58:269-74.
- [19] Gurung P, Sherchan JB, Pai K. Histopathological based retrospective study of oral keratotic white lesions in Manipal health systems-hospital. *Scientific World*. 2012;10(10):70-77.
- [20] Bokor-Bratic M, Vuckovic N, Mirkovic S. Correlation between clinical and histopathology diagnosis of potentially malignant oral lesions. Arch oncol. 2004;12:145-47.
- [21] Onofre MA, Sposto MR, Navarro CM, Motta ME, Turatti E, Almeida RT. Potentially malignant epithelial oral lesions: discrepancies between clinical and histopathologic diagnosis. *Oral Dis.* 1997;3:148-52.
- [22] Mishra M, Mohanty J, Sengupta S, Tripathy S. Epidemiological and clinicopathological study of oral leukoplakia. *Indian J Dermatol Venereol Leprol*. 2005;71:161-65.
- [23] Bouquot JE, Gorlin RJ. Leukoplakia, lichen planus, and other oral keratoses in 23,616 white Americans over the age of 35 years. Oral Surg Oral Med Oral Pathol. 1986;61:373–81.
- [24] Sudhakar S, Praveen Kumar B, Prabhat MP. Prevalence of oral mucosal changes in Eluru, Andhra Pradesh (India) - An institutional study. J Oral Health Comm Dent. 2011;5:42-46.

#### PARTICULARS OF CONTRIBUTORS:

- 1. Assistant Professor, Department of Oral & Maxillofacial Pathology, S.B Patil Dental College and Hospital, Bidar, Karnataka, India.
- 2. Professor and HOD, Department of Oral & Maxillofacial Pathology, Narayana Dental College & Hospital, Nellore, AP, India.
- 3. Professor, Department of Oral & Maxillofacial Surgery, S.B Patil Dental College and Hospital, Bidar, Karnataka, India.
- 4. Reader, Department of Oral & Maxillofacial Surgery, Daswani Dental College & Hospital, Kota, Rajasthan, India.
- 5. Post Graduate Student, Department of Oral Medicine & Radiology, MNR Dental College, Sanga Reddy, Telagana, India.
- 6. Graduate Student, Ragas Dental College, Chennai, Tamil Nadu, India.
- 7. Consulting Oral & Maxillofacial Surgeon, Life Prime Dental Hospital, Hyderabad, Telangana, India.
- 8. Director, Dentomax Dental & Maxillofacial Solutions, Hyderabad, Telangana, India.

#### NAME, ADDRESS, E-MAIL ID OF THE CORRESPONDING AUTHOR:

Dr. Mohammed Abidullah,

Assistant Professor, Department of Oral & Maxillofacial Pathology, S.B Patil Dental College and Hospital, Bidar, Karnataka-585401, India. E-mail: abidkhan19832512@gmail.com

FINANCIAL OR OTHER COMPETING INTERESTS: None.

Date of Submission: Sep 22, 2015 Date of Peer Review: Oct 28, 2015 Date of Acceptance: Nov 07, 2015 Date of Publishing: Feb 01, 2016